



---

## CASE REPORT

### CONSERVATIVE MANAGEMENT OF TEMPOROMANDIBULAR JOINT DYSFUNCTION: A CASE REPORT

#### Om Wadhokar

Resident, Department of Musculoskeletal Physiotherapy, Ravi Nair Physiotherapy College, Datta Meghe Institute of Medical Sciences Sawangi(M), Wardha, India.

Email – [wadhokarom@gmail.com](mailto:wadhokarom@gmail.com)

#### Corresponding Author:

#### Om Wadhokar

Resident, Department of Musculoskeletal Physiotherapy, Ravi Nair Physiotherapy College, Datta Meghe Institute of Medical Sciences Sawangi(M), Wardha, India.

Email – [wadhokarom@gmail.com](mailto:wadhokarom@gmail.com)

#### ABSTRACT:

Temporomandibular joint dysfunction are more common in females and less common in males causative agents are considered to bruxism, stress, eating habits, smoking, excessive kissing, trauma, anterior disc displacement are the major causes of the temporomandibular joint dysfunction. Here we present a 22 year old male presented with difficulty in mouth opening since one week for which the patient was referred to the physical therapy OPD where assessment was done the pre treatment NPRS score was 6/10. The patient received treatment for one week which consist of TENS, Mobilization, range of motion exercises which showed improvement in the mouth opening and reduction in pain. We conclude that a well planned physical therapy intervention is effectibve in reducing pain and spasm of the muscle for more significant results a long term study should be conducted.

**Keywords:** Temporomandibular Joint dysfunction, Tooth extraction, physical therapy, joint mobilization, case report/.



## INTRODUCTION

Temporomandibular joint is a synovial joint between the temporal bone and mandible, for proper mouth opening and closing both left and right Temporomandibular joint must work together for proper harmony, the causes Temporomandibular joint dysfunction(TMJ) are due to excessive mechanical stress on the TMJ which are due to certain stress induced disorders of TMJ which include Bruxism which means excessive clenching of the teeth and oral parafunctional habits in daily life such as smoking, tobacco chewing which leads to irreversible damage in the joint tissue[1]. A study conducted in year 2019 assessed the relation between the work induced stress and Temporomandibular joint dysfunction led to an assumption stating excessive mental stress at work place is related to TMJ dysfunction[2]. a study conducted in 2021 which revealed 50% positive association between stress and TMD across various job categories and TMJ clicking was significant in musicians, other review assess the relation between the sleep quality and Temporomandibular joint dysfunction which revealed positive relation between poor sleep quality and Temporomandibular joint dysfunction [3,4]. Quality of life of adults also has an impact on the Temporomandibular joint a study suggest that quality of life is affected in all axis I TMD patients, especially in group I and III with higher pain intensity and disability as compared to group II another study reveal that the prevalence of Myofascial pain and other joint condition is significantly higher levels of depression and somatization [5,6]. Further study revealed that a good portion of individual suffering from TMD were depressed and experienced moderate to severe somatization[6].

## PATIENT PRESENTATION

Here we present a 22 year old male reported to the Out patient department of physiotherapy with a chief complaints of pain in bilateral Temporomandibular joint with reduced mouth opening since one week after tooth extraction of left upper molar tooth. Patient also mentioned a history of multiple episodes of migraine in past 5 months. Patient also mentioned the history of smoking since 1 year. The patient was assessed in supine lying position. The built is ectomorphic. On observation while on mouth opening the chin tends to deviate on the left side, no apparent swelling or wound was present. On palpation over the TMJ clicking was heard on palpation grade II tenderness was present over the right TMJ. And popping of the is felt in the right TMJ on mouth opening. The maximum mouth opening measured for the patient was two fingers as show in figure 1 below



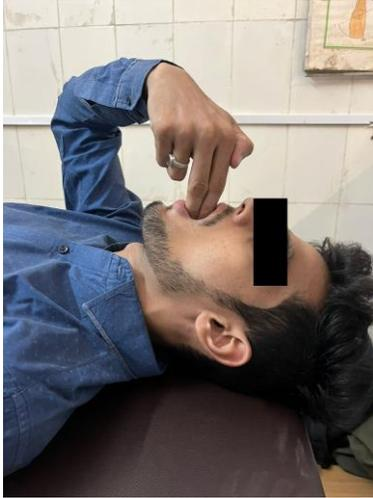

On assessment the pain intensity on numerical pain rating scale was 6/10 on the range of motion assessment for the TMJ is mentioned in table 1 below.

Movement	Range of Motion
Mouth opening	25mm
Protrusion	20mm
Left deviation	15mm
Right deviation	20mm

#### **TIMELINE:**

15/06/2022 patient undergone left upper molar tooth extraction. 30/06/2022 patient presented to physiotherapy OPD for the reduced mouth opening and pain over the right TMJ. 01/07/2022 physiotherapy treatment was started.

#### **DIAGNOSTIC ASSESSMENT:**

X-ray was done which revealed reduced joint space on right Temporomandibular joint



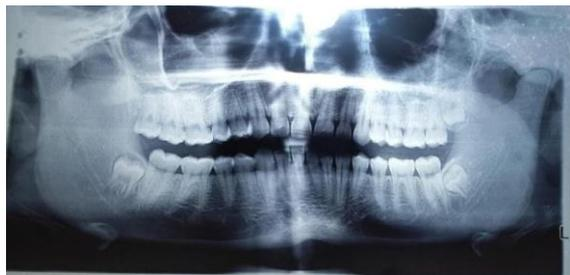

### MANAGEMENT:

The treatment started with pain modulation with Transcutaneous Electrical Stimulation application over the both TMJ and grade I and II mobilization for pain relief. Range of motion exercises for maintaining available Range of motion. Grade III posterior joint mobilization for both the TMJ for improving mouth opening by correcting joint tracking. Goldfish exercises for maintaining the flexibility of the bilateral TMJ. Patient was advised hot fermentation at home to reducing pain.

Intervention	Dosage	Rationale
Transcutaneous Electrical Nerve Stimulation (Figure 2)		To Reduce pain
Grade I and II Joint Mobilization	8 repetition 3 sets	To reduce pain
Grade III posterior Mobilization (figure 3)	8 repetition 3 sets	To stretching the capsule and correct the joint tracking
Goldfish Exercises	10 repetition with the tongue to the palate and perform mouth opening protrusion and lateral deviation.	To stretching the capsule and maintain and improve range of motion`



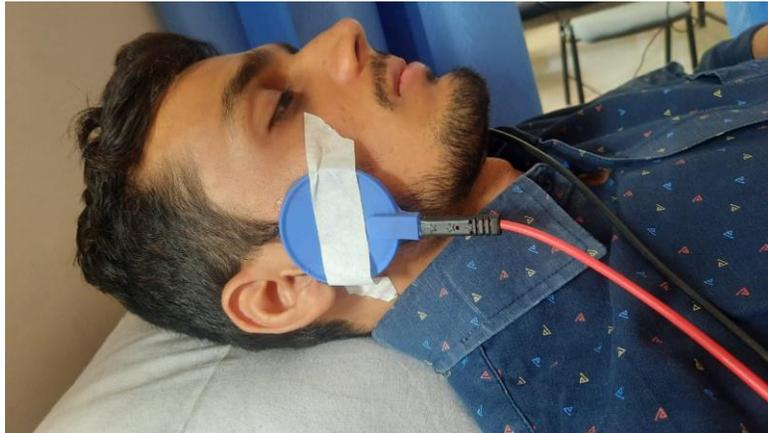

**Figure 2: Application of TENS**



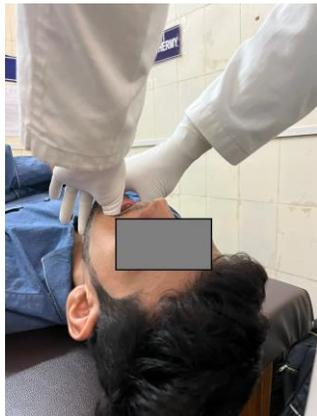

**Figure 3 Showing Grade III mobilization to TMJ**

**Follow up and outcome**

Post one week follow up patient NPRS score came down to 4/10(6/10 pre treatment). The improvement of the range of motion in mentioned in the table below

Movement	Range of Motion (Pre treatment)	Range of Motion (post Treatment)
Mouth opening	25mm	30mm
Protrusion	20mm	20mm
Left deviation	15mm	20mm



Right deviation	20mm	23mm
-----------------	------	------

## DISCUSSION:

A study was conducted by Egle Lendraitiene et, al on the association of changes in cervical range ROM and Temporomandibular joint ROM in Quality of life of individuals with migraine the intervention given was aerobic exercises along with postural correction for these patient has shown good improvement in the pain and ROM in the individuals(10). Aggarwal A, and Keluskar V. studied physiotherapy as an adjuvant treatment for Temporomandibular joint this review highlight the role of physiotherapy in the rehabilitation of the Temporomandibular joint pain (11) . Melissa Joan Pierson studied the effect of massage therapy on Temporomandibular joint dysfunction in this the treat session was given for 5 weeks and the duration was 45min the report shows significant reduction in pain in patient with symptoms of Temporomandibular joint dysfunction(12). W.A. Abboud et, al conducted a study on the comparison of two physiotherapy programme for rehabilitation they concluded that the physiotherapy programme with immediate postoperative full range of motion mobilization achieves better results that physiotherapy prorgamme with gradual controlled increase in range of motion(13). Maryam Ghodrati et, al. Conducted a study on adding TMJ treatment to routine patient with neck pain they concluded that the reading on VAS and NDI Were of clinical importance(14–16).

## CONCLUSION:

We concluded that active release technique, joint mobilization, strength training, stretching exercises, virtual reality and bruxisism splint showed an significant positive result by improving the pain, range of motion, resisted isometric contraction and diet modification. Reduction in symptoms and improvement in overall quality of life of a 25 year old patient.

## Author’s Contribution:

All Authors’ Contributed Equally

## Funding:

None

## Conflict of Interest:

All Author’s Declare no Conflict of Interest



---

## References:

1. Craane B, Dijkstra PU, Stappaerts K, De Laat A. Randomized Controlled Trial on Physical Therapy for TMJ Closed Lock. *J Dent Res.* 2012 Apr 1;91(4):364–9.
2. Wänman A, Marklund S. Treatment outcome of supervised exercise, home exercise and bite splint therapy, respectively, in patients with symptomatic disc displacement with reduction: A randomised clinical trial. *J Oral Rehabil.* 2020;47(2):143–9.
3. Nicolakis P, Erdogmus B, Kopf A, Djaber-Ansari A, Piehslinger E, Fialka-Moser V. Exercise therapy for craniomandibular disorders. *Arch Phys Med Rehabil.* 2000 Sep 1;81(9):1137–42.
4. Yoshitake H. Development and clinical application of a new mouth-opening exercise device that induces a protrusive sliding movement of the mandibular condyle and increases the hinge mobility of the temporomandibular joint. *J Oral Maxillofac Surg Med Pathol.* 2019 Mar 1;31(2):131–4.
5. Lin CL, Kuo YC, Lo LJ. Design, manufacture and clinical evaluation of a new tmj exerciser. *Biomed Eng Appl Basis Commun.* 2005 Jun 25;17(03):135–40.
6. Almedhesh SA, Elgzar WT, Ibrahim HA, Osman HA. The effect of virtual reality on anxiety, stress, and hemodynamic parameters during cesarean section: A randomized controlled clinical trial. *Saudi Med J.* 2022 Apr;43(4):360–9.
7. Active Release Techniques [Internet]. Physiopedia. [cited 2022 Jun 1]. Available from: [https://www.physio-pedia.com/Active\\_Release\\_Techniques](https://www.physio-pedia.com/Active_Release_Techniques)
8. Nambi G, Abdelbasset WK. Efficacy of Maitland joint mobilization technique on pain intensity, mouth opening, functional limitation, kinesiophobia, sleep quality and quality of life in temporomandibular joint dysfunction following bilateral cervicofacial burns. *Burns J Int Soc Burn Inj.* 2020 Dec;46(8):1880–8.
9. George JW, Tunstall AC, Tepe RE, Skaggs CD. The effects of active release technique on hamstring flexibility: a pilot study. *J Manipulative Physiol Ther.* 2006 Apr;29(3):224–7.
10. Lendraitiene E, Smilgiene L, Petruskeviciene D, Savickas R. Changes and Associations between Cervical Range of Motion, Pain, Temporomandibular Joint Range of Motion and Quality of Life in Individuals with Migraine Applying Physiotherapy: A Pilot Study. *Medicina (Mex).* 2021 Jun;57(6):630.



11. Aggarwal A, Keluskar V. Physiotherapy as an adjuvant therapy for treatment of TMJ disorders. *Gen Dent*. 2012 Mar 1;60(2):e119-22.
12. Pierson MJ. Changes in Temporomandibular Joint Dysfunction Symptoms Following Massage Therapy: A Case Report. *Int J Ther Massage Bodyw*. 2011 Dec 31;4(4):37–47.
13. Abboud WA, Yarom N, Yahalom R, Joachim M, Reiter S, Koren O, et al. Comparison of two physiotherapy programmes for rehabilitation after temporomandibular joint arthroscopy. *Int J Oral Maxillofac Surg*. 2018 Jun 1;47(6):755–61.
14. Ghodrati M, Mosallanezhad Z, Shati M, Noroozi M, Moghadam AN, Rostami M, et al. Adding Temporomandibular joint treatments to routine physiotherapy for patients with non-specific chronic neck pain: A randomized clinical study. *J Bodyw Mov Ther*. 2020 Apr 1;24(2):202–12.
15. Chitale N. A REVIEW ON MUSCULOSKELETAL SCREENING IN GIRLS AND BOYS AGED BETWEEN 5 AND 12 YEARS. *J Med Pharm Allied Sci*. 2021 Oct 15;10(4):3120–4.
16. Dhage P, Naqvi WM, Arora SP, Kulkarni CA. A reliability test for its efficacy in Smartphone application for Computing joint range of motion: A Research Protocol [Internet]. *Protocol Exchange*; 2021 Jul [cited 2021 Nov 12]. Available from: <https://protocolexchange.researchsquare.com/article/pex-1551/v1>